

Case Report

Clinical and mutational spectrum of Colombian patients with Pelizaeus Merzbacher Disease

Heterogeneidad clínica y mutacional en pacientes colombianos con Pelizaeus Merzbacher

Harvy Mauricio Velasco Parra^{1,2,3}, Silvia Juliana Maradei Anaya¹, Johanna Carolina Acosta Guio^{1,3}, Clara Eugenia Arteaga Diaz¹, Juan Carlos Prieto Rivera4,5

¹Maestria en Genética Humana, Facultad de Medicina, Universidad Nacional de Colombia

² Hospital Militar Central, Bogotá, Colombia,

³ Instituto de Ortopedia Infantil Roosevelt, Bogotá, Colombia.

⁴Genetica Medica, Faculty of Medicine, Pontificia Universidad Javeriana.

Abstract

⁵ Hospital La Victoria, Bogotá, Colombia.

Velasco PHM, Maradei ASJ, Acosta GJC, Arteaga DCE, Prieto RJC. Clinical and mutational spectrum of Colombian patients with Pelizaeus Merzbacher Disease. Colomb Med (Cali). 2018; 49(2): 182-187. DOI: 10.25100/cm.v49i2.2522

© 2018 Universidad del Valle. This is an Open Access article distributed under the terms of the Creative Commons Attribution License, which permits unrestricted use, distribution and reproduction in any medium, provided that the original author and the source are credited.

Article history:

Received: 09 September 2016 Revised: 25 May 2017 Accepted: 02 November 2017

Keywords:

Pelizaeus Merzbacher disease, child development, developmental disorders, myelin sheath, Myelin proteolipidic protein, PLP1

Palabras clave:

Enfermedad de Pelizaeus Merzbacher, desarrollo infantil, discapacidades del desarrollo, vaina de mielina, proteína proteolipídica de la mielina

their genotypic and phenotypic characteristics and heterogeneity.

years of age. Mean age at onset of symptoms was 8 months. Mean age heterogeneidad de esta enfermedad en nuestra población. at diagnosis was 5 years 5 months, being classic PMD most frequently Hallazgos clínicos: Todos los pacientes analizados fueron de sexo documented. All cases had abnormalities in neuroimages.

molecular confirmation was not considered necessary given their algún tipo de anormalidad en el estudio imagenológico cerebral. mutations and in/dels and performing a copy number variation mundial en la que se inicia con estudio para duplicación / deleción. analysis for the detection of gene dosage alterations.

Resumen

Case Presentation: Pelizaeus Merzbacher Disease (PMD) is an Descripción del caso: La enfermedad de Pelizaeus Merzbacher es una X-linked developmental defect of myelination that causes childhood leucodistrofia ligada al X que causa encefalopatía espástica crónica chronic spastic encephalopathy. Its genetic etiology can be either a en la infancia. Su etiología es genética, por duplicaciones u otros duplication (or other gene dosage alterations) or a punctual mutation trastornos de la dosis génica o mutaciones puntuales del gen PLP1, at the PLP1 locus. Clinically, it presents with developmental delay, lo que condiciona la formación anormal de las vainas de mielina nystagmus and, spasticity, supported by neuroimaging in which principalmente en el sistema nervioso central. Clínicamente se the defect of myelination is evident. We present a series of seven caracteriza por un cuadro de retardo del neurodesarrollo, nistagmus y Colombian patients diagnosed with this leucodystrophy, describing espasticidad, con neuroimágenes que evidencian la dismielinización. Presentamos una serie de siete casos colombianos con esta Clinical Findings: All patients included were male, 6 months to 16 leucodistrofica en la que describimos fenotípica y genotípicamente la

diagnosed, as compared to the connatal phenotype. All cases had a masculino, con edad promedio de inicio de síntomas hacia los primary diagnosis of developmental delay on 100%, and in 28.7% of ocho meses de vida. La edad media al diagnóstico fue de 5 años 5 cases, early onset nystagmus was described. 85.7% of patients had meses, siendo más frecuente el diagnóstico de PMD clásica que el spasticity, 71.4% cerebellar signs, 57.0% hypotonia, and 28.5% had tipo connatal. Se describe retardo del desarrollo motor en el 100% an abnormal movement disorder. Only three patients were able to de los casos, acompañado de nistagmus en el 28.7% 85.7% de los achieve gait, though altered. In the two patients who had a diagnosis casos tenía algún grado de espasticidad, 71.4% signos cerebelosos, of connatal PMD maturational ages in danger zones according to 57.0% hipotonía, y hasta en 28.5% se evidenciaron movimientos the WHO Abbreviated Scale of Psychosocial Development were anormales. Solo tres pacientes lograron marcha, aunque patológica. En los dos pacientes con la forma connatal se documentó una edad Molecular Analysis and Results: Molecular studies were used in the maduracional motora en el rango de Alerta, de acuerdo a la escala majority of the cases to confirm the diagnosis (85.7%). For two cases abreviada del desarrollo de la OMS. En todos los casos se detectó

affected male brothers had already been tested. PLP1 gene dosage Estudios Moleculares y Resultados: El diagnóstico molecular se alterations (duplications) were found in 28.5% of the patients (two empleó en la mayoría de los casos (85.7%), encontrando alteraciones siblings), whereas three different single nucleotide variants were detected. en la dosis génica en el 28.5 % y tres diferentes mutaciones puntuales. Clinical Relevance: According to these findings, as authors we Relevancia clínica: Dados los hallazgos en los resultados del estudio propose the diagnostic algorithm in Colombian population to begin molecular, sugerimos que en el abordaje diagnóstico confirmatorio on a high clinical suspicion, followed by paraclinical extension, para la población colombiana se debería contemplar en un mismo moving on to the molecular confirmation by using approaches to tiempo tanto la secuenciación como el estudio de variantes del simultaneously sequence the PLP1 gene in order to detect point número de copias del gen afectado, contrario a lo sugerido en literatura

Corresponding author:

Harvy Mauricio Velasco Parra, Masters in Human Genetics, Faculty of Medicine, Universidad Nacional de Colombia, Carrera 45 # 26-85 Edificio 426, Telephone: 57(1)3165000 Ext. 11631 - 11620, E-mail: hmvelascop@ unal.edu.co.

Introduction

Pelizaeus Merzbacher Disease (PMD) is a chronic pediatric leukoencephalopathy caused by disorders of the axonal myelination and the myelin metabolism in the oligodendrocytes, reported for the first time on 1885 by doctor Friedrich Pelizaeus¹ and revisited on 1910 by Ludwig Merzbacher². Its genetic etiology affects the expression of the Proteolipidic Protein type 1^{3,4}, varying from hemizygous mutations to gene dosage alterations of the PLP1 (Xq22). Given the location of the causal gene, PMD is inherited in a X-linked recessive manner³.

Although clinical manifestations are heterogeneous^{5,6}, the most relevant neurological signs are nystagmus, developmental delay, spasticity, along with neuroimaging supporting aberrant myelination of the Central Nervous System (CNS) compromising primarily the periventricular white matter, with a tigroid striation pattern that responds to the conservation of myelinated islets, and also an alteration of the N-acetyl aspartate and choline profiles on the brain magnetic resonance spectroscopy^{5,7}.

Unlike other leukodystrophies in which there is a period of normal cortical myelination an then comes a disruption resulting in the lost of myelin sheaths (demyelination), PMD has, from the beginning, an abnormal or low production of this very important protein (hypomyelination), due to a damage on the PLP1 gene coding for the Protelipidic Protein type 1 that interferes with the oligodendrocyte synthesis of fully functional myelin sheaths and probably also affects the peripheral function of myelinated axons^{3,8}.

PMD corresponds to a larger group of neurological phenotypes known as PLP1 related disorders, all being allelic diseases: Connatal PMD, Classic PMD, Nule Syndrome (NS), Complicated Hereditary Spastic Paraplegia type 2 (SPG2) and Uncomplicated Spastic Paraplegia type 2, ranging in a wide variety of clinical manifestations which variability is not yet completely understood^{5,9}.

In general, PLP1 gene duplications result in a classical form of PMD, nonsense mutations in either form of SPG2 and connatal form of PMD, and other monoallelic mutations have been related to less circumscribed clinical phenotypes⁶. Patients suffering from a connatal form of PMD, the most severe phenotype, have histopathological studies revealing complete absence of myelination in the brain, explaining the rapid clinical deterioration and suggesting tan death of these patients may respond to nervous conduction alterations in brain control centers. There's also a phenotype of patients with clinical and radiological traits almost identical to those in PMD, with no PLP1 mutations detected, classified as PMD like (PMDL) syndrome⁹.

Frequently, the connatal form of PMD is expressed during the first weeks of life, through key findings in the clinical neurological examination, that include pendular nystagmus, hypotonia and laryngeal stridor; later in life, seizures and sever motor deficits appear, and hypotonia turns to weakening limb spasticity; affected patients may never walk¹⁰. Verbal language is limited, but patients understand simple orders and can follow them. Affected individuals with the connatal form of PMD die in infancy, usually secondary to respiratory or deglutition complications, such as bronchoaspiration⁹.

Classic PMD is characterized in the first stages of disease by nystagmus, hypotonia and tremor in male affected patients, joint progressively by ataxia and spastic quadriparesis in the school age. Motor impairment of the limbs is less severe tan that presented in the connatal form, and patients can frequently achieve walking even if requiring special aids, and have better control of voluntary movement of the upper limbs^{9,11}. Classic PMD affected males also have improved cognitive development, with acceptable speech. Survival rates in this patients have been described to be up to the seventh decade of life.

On the other hand, NS patients suffer from a less harmful condition also caused by large deletions or damaging mutations resulting in loss of PLP1 protein product. As the phenotype is thought to be less severe than the other forms of PMD, some case series have even considered NS to be another variant of Complicated SPG29. Interestingly, it has been described NS affected individuals to have a multifocal demyelinating neuropathy^{8,12} sometimes being the only clinical feature of the syndrome; NS patients do not present with nystagmus, their spastic paraplegia is mild, affecting primarily the lower limbs, and ataxic compromise may vary. Another differential diagnosis to consider is SPG2, an allelic disorder to PMD and NS, consisting of an heterogeneous constellation of clinical phenotypes primarily characterized by weakening and progressive lower limb spasticity during the first decade of life, with previous normal motor development. Patients can also have nystagmus, optic atrophy, dysarthria, ataxic features and variable range of intellectual disability; however, symptoms appear to be less compromising tan those presenting in classic PMD. Most of mutations detect on individuals diagnosed with SPG2 are missense⁸. Also, it is worth mentioning that SPG2 affected males can reproduce, while there are no reports of PMD affected males who have descendants9.

This article describes seven Colombian individuals with clinical, paraclinical and molecular diagnosis of PMD, through phenotype and gene variant characterization.

Ethical approval

Written informed consent was obtained from patient's parents / legal guardians for publication of this report. Copies of the written consents are available for review by the Editors of this journal and are kept within the clinical records of each patient.

This study was approved by the ethics committee of the Faculty of Medicine of Universidad Nacional

Case series presentation

Seven individuals ages 6 months to 16 years (4 probands, 3 male relatives of the probands), diagnosed clinically, paraclinically and molecularly as Pelizaeus Merzbacher patients, attended in different medical care centers in Colombia (Fig. 1). They underwent clinical evaluations, neuroimaging (i.e. brain MRI), electro diagnosis (evoked visual and auditory potentials, electromyography, neural conduction velocity tests, computerized testing of gait), biochemical testing (i.e. blood and urine amino acids) and genetic testing (karyotyping, deletion/duplication analysis of PLP1 or whole gene sequencing of PLP1, targeted mutation studies). Also, we applied the PMD functional disability scoring system and the WHO Abbreviated Scale of Development to assess the degree of developmental retardation and disability on our patients¹³.

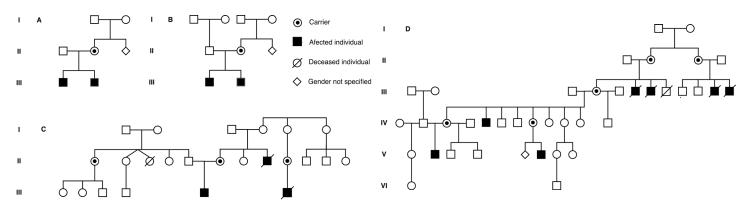

Figure 1. Pedigrees of families of the participant individuals. Note that patients are cite don the tables with their assigned pedigree numbers.

Methodologies used for the genetic testing of PLP1 gene were either multiplex ligation-dependent probe amplification (MLPA) using SALSA P022 A1 or B1 and P071 kits (MRC-Holland), which tested for deletions or duplications, whole gene sequencing by Sanger method for the detection of point mutations or small in/dels, or QT-PCR to confirm the presence of family mutations. In order to evaluate the impact of the molecular alterations detected, we used software as PolyPhen - 2 v.2.1 (http://genetics. bwh.harvard.edu/pph2/), HumVar model (http://genetics.bwh. harvard.edu/pph2) and SIFT (http://sift.jcvi.org) to predict pathogenic or benign changes on the PLP1 proteic product, having as reference sequence the one published under the entry NM_000533.3 (NCBI RefSeq, http://www.ncbi.nlm.nih.gov/ nuccore) in the NCBI public databases.

Results

All patients were male, 6 months to 16 years of age, one of them died by the age of 5 due to complications of a respiratory infection. Mean age of onset of symptoms was 8 months, presenting with developmental delay on 100% of the cases and early onset nystagmus in 28.7%. Mean age at diagnosis was 5 years 5 months, being classic PMD most frequently diagnosed, in five cases, whereas the connatal phenotype was only present in two of the patients, (28.5%).

In our sample, two patients had history of cerebral palsy, being an actual comorbidity in only one of them. It is worth saying that all patients exhibited some level of speech delay or learning difficulties, and that only two were going to school.

In the physical examination, 57.0% of the patients had horizontal nystagmus while the others had the classic rotatory phenotype; none of them had oculomotor palsy or optic nerve atrophy; three individuals had any degree of sensorineural hearing loss. 57.0% showed signs of hypotonia, 28.5% an abnormal movement disorder, 71.4% any cerebellar signs, 85.7% any degree of spasticity, annotating that only three achieved gait with evident difficulties.

As for the two patients who had diagnosis of connatal PMD, it was documented both had experienced swallowing or deglutory disorders, history of seizures, microcephaly (in just one of them) and maturational ages in danger zones according to the WHO Abbreviated Scale of Psychosocial Development (WHO Abbreviated Scale of Psychosocial Development, https://www. unicef.org/bolivia/integrated_local_development_1480.htm).

When testing them for the PMD functional disability scoring system, all seven individuals had any level of disability, being moderate in 57.0% of the patients (10 to 20 points) or severe in 28.5% (under 10 points); it was not possible to evaluate the score on one patient given his very young age (Clinical endpoints shown in Table 1).

Neuroimaging of patients with classic PMD showed evidence of T2 hyperintensities both diffuse or periventricular in the

Table 1. Results from the clinical evaluation of patients with Pelizaeus Merzbacher Disease.

Clinical features	1. III - 1	1. III - 2	3. III - 7	2. III - 2	2. III - 1	4. V - 2	3. III - 6
Age at onset	2 yr	14 ms	6 ms	5 yr	1 yr	6 ms	0 ms
Age at diagnosis	5 yr 11 ms	2 yr y 8 ms	1.5 yr	9 yr	12 yr	7 yr	3 ms
First symptoms	No head support DI or crawling	D. Nystagmus.	DD. Hypotonia.	DD	DD	No head support or crawling	Laryngeal stridor Nystagmus
DD/ID	(+)	(+)	(+)	(+)	(+)	(+)	(+)
Nystagmus	Horizontal	Horizontal.	Rotatory	Rotatory	Rotatory	Horizontal	Horizontal
Language alteration	(+)	(+)	(+)	(+)	(+)	(+)	NA
Spasticity	(+)	(+)	(+)	(+)	(+)	(+)	(-)
Walking	(-)	(-)	(-)	(+)	(+)	(+)	NA
Swallowing issues	(-)	(-)	(+)	(-)	(-)	(-)	(+)
Hypotonia	(-)	(+)	(+)	(-)	(-)	(+)	(+)
Dysmetria/ Dysdiadochokinesia / Ataxia	(+)	(+)	(-)	(+)	(+)	(+)	(-)
PMD disability scoring system	8 PTS	11 PTS	2 PTS	14 PTS	18 PTS	13 PTS	NA
WHO ASC	72 PTS	94 PTS	29 PTS	115 PTS	86 PTS	100 PTS	25 PTS

yr: Year. ms: Months. DD: Developmental delay. ID: Intellectual disability. NA: Not applicable. PTS: Points. WHO ASC: World Healt Organization Abbreviated Scale of Development. (+): Present. (-): Absent.

supratentorial withe matter. Other encephalic structures such as the brainstem, basal nuclei and cerebellum showed no abnormalities. In the connatal form affected individuals, we also observed hypo intensities of the basal nuclei and grey matter atrophy. 42.8% of the patients presented abnormal evoked auditory potentials and 28.5% abnormal evoked visual potentials; only one patient had abnormal neuro conduction velocities en another one had high levels of Mio inositol when tested for brain spectroscopic patterns.

Molecular studies were used in the majority of the cases to confirm the diagnosis. For two cases molecular confirmation was not considered necessary given their affected male brothers had already been tested. PLP1 gene dosage alterations (duplications) were found in 28.5% of the patients (two siblings), whereas three different single nucleotide variants were detected: c.140T>C (p.I47T), a missense variant classified as pathogenic, and two previously unreported alterations, the c.609C>T (p.Q99X) nonsense variant in two patients, and in one patient the c.152T>A (p.F51Y) missense variants. Laboratory endpoints are shown in Table 2.

Discussion

We present one of the first Latin-American series of patients with clinical diagnosis and molecular confirmation of Pelizaeus Merzbacher disease, being the classical form more frequent than the connatal form in the evaluated patients.

Developmental delay associated with nystagmus was key to diagnosis, both present in 100% of the cases. Along with the high clinical suspicion, supporting neuroimaging and molecular analysis permit an appropriate genetic counseling.

Connatal form of PMD is less frequent and far more severe than the classic phenotype. In our study, it is to note patients with the connatal form showed worse scores of disability (High severity scores in the PMD Disability Scoring System) and more pronounced developmental delay, and those continue to worsen until their deaths.

Diagnosis can be mistaken primarily with SPG2, also caused by mutations on the PLP1 gene, differing on signs such as autonomic dysfunction and characteristic paraplegia. NS, a variant of the PMD spectrum, presents as a periphery demyelinating neuropathy. Among other differential diagnosis we can count Krabbe disease, Canavan disease, other leukodystrophies and cerebral palsy. Connatal form of PMD is more severe than the classical form, a verifiable fact in our series, and with a reported expectancy of life lower than the first decade of life.

Point mutations were more frequently found, disregarding previous reports where >50% of PLP1 alterations are duplications. Case series have reported point mutations as the etiology of PMD related phenotypes in nearly 30% of male affected patients, yet we report them to be present in 71.5% of our cases and cannot rule out a signature genetic background for Latin-American patients with PMD, despite simple size (Scheme of mutations found in Figure 2).

PLP1 gene is located in chromosomal region Xq22, with a 17 kb length, 7 exons and 6 introns. Exon 1 only transcribes the start codon, while exons 2, 3, 4, and 5 encode the hydrophobic domains and the hydrophilic chains of the protein. C-terminal transmembrane domain is encoded by exons 6 and 7. Besides the C-terminal hydrophilic domain, exón 7 contains the 3'UTR^{14,15}. PLP1 is further translated into the proteolipid protein 1 (PLP1), a 276 aminoacid peptide, or the isoform called DM20, which loses 35 residues inside its intracellular loop. Both PLP1 and DM20 are highly hydrophobic membrane proteins, accounting for up to 50% of compact myelin proteins in the central nervous system of the adult¹⁶. PLP1/DM20 exact way of functioning has

Table 2. Results from the paraclinical evaluation of patients with Pelizaeus Merzbacher Disease.

Paraclinical evaluation	1. III - 1	1. III - 2	3. III - 7	2. III - 2	2. III - 1	4. V - 2	3. III - 6
Connatal absence or myelin on MRI	(-)	(-)	(+)	(-)	(-)	(-)	(+)
MRI Hyperintensities localization	SC PV	Diffuse	Diffuse	PV	PV / PaV	PV / PaV	Diffuse
Cerebral Spectroscopy	ND	Normal patterns	PV white matter irregular signal on T2	Normal patterns	Normal patterns	PV posterosupe- rior white matter irregular signal on T2	Normal patterns
Auditory Evoked Potentials.	Auditory desyn- chrony. Type A tympanometry.	Auditory desynchrony vs. Auditory neuropathy. Severe compromise of physiological thresholds	Normal patterns	Normal patterns	Normal patterns	Normal patterns	Normal patterns
Visual Evoked Potentials.	Retrocorneal functional disorder	Diffuse compromise of retinocorial pathways with axonal lost pattern	Normal patterns	Normal	Normal patterns	Normal patterns	ND
NCV	Normal patterns	Peroneal axonal neuropathy	ND	Normal patterns	Normal patterns	Normal patterns	ND
EMG	Normal patterns	Normal patterns	ND	Normal patterns	Normal patterns	Normal patterns	ND
As worth spasticity index	xUL 2 / IL 4	UL 2 / IL 3	UL / IL 4	UL 1+ / IL 2	UL 1+ / IL 1+	RB 1+ / LB 1	NA
PLP1 molecular analysis	Complete duplication	Complete duplication	c.140T>C (p.I47T) hemizygous	c.609C> T (p.Q99X) hemizygous	c.609C> T (p.Q99X) hemizygous	c.152T> A (p.F51Y) hemizygous	c.140T> C (p.I47T) hemizygous

(+): Present. (-): Absent. MRI: Cerebral magnetic resonance imaging. NA: Not applicable. SC: Subcortical. PV: Periventricular. PaV: Paraventricular. ND: not data. NCV: Nerve conduction velocities. EMG: Electromyography. UL: Upper Limbs. IL: Inferior limbs.

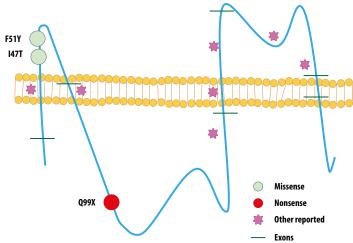

Figure 2. Schematic view of mutations found in our patients and previously reported mutations affecting PLP1 protein.

not been described precisely to date; however, it is clear they are needed for assembly and stability of the myelin sheath, and as before mentioned, PLP1 mutations have been widely studied as cause of PMD and SPG2. Studying male affected patients and animal models has led us to defy PLP1/DM20 actively participate in the synthesis of myelin intraperiod line, myelin compaction, myelin sheath adhesion to oligodendrocyte membrane, etc. A wide range of mutations in PLP1 has been described, recurrently detecting a whole gene duplication as the most frequent alteration¹⁷⁻¹⁹.

Mutation c.140T>C found in our patients with the connatal form of the disease has already been reported by Hoffmann *et al.* in patients with classic PMD⁵. Grossi *et al.*²⁰, reported a similar mutation in a patient with a classic phenotype, an exon 2 microduplication (c.134_140dup7) that caused a frameshift (p.Ile47IlefsX4) and resulted in a truncated protein product, 4 aminoacids downstream²¹. We believe it is important to establish the biochemical functionality of I47 position on the myelin proteolipidic protein to evaluate its impact on the connatal phenotype of PMD disease, given that there are not functional studies to this date that prove in vitro or in vivo effects.

Nonsense mutation c.609C>T (p.Q99X) and missense mutation c.152T>A (p.F51Y) have not been previously reported as causes of PMD disease, but both their SIFT and PolyPhen scores suggest they are damaging (0.82 and 0.98 Polyphen scores respectively). This variants express as a compromise of two functional domains of the PLP1 protein: c.609C>T (p.Q99X) affects the cytoplasmic domain while c.152T>A (p.F51Y) affects an extracellular topological domain^{14,16}.

In a smaller percentage of cases triplications and other dosage alterations in the PLP1 gene have been reported, and less than 2% of cases so far reported have shown a complete or partial deletion of the gene²²⁻²⁴.

Conclusions

To our knowledge, this is not only one of first Latin-American case series but the larger one, presenting the main characteristics of the clinical diagnosis and molecular signatures of PMD male affected patients, being the classical form overall more frequent than the connatal form. Both patients with the connatal form of the disease had severe disability scores and poor vital prognosis, despite having the chance of an earlier diagnosis.

According to our results, we propose that for our population the diagnostic algorithm begins on a high clinical suspicion, followed by paraclinical extension in which neuroimaging is crucial, moving on to the molecular confirmation by using approaches to simultaneously sequence the PLP1 gene in order to detect point mutations and in/dels and performing a deletion/duplication analysis for the detection of gene dosage alterations.

In spite of the incapacitating character of this disease, patients with less severe or moderate forms of PMD have rather normal life expectancy, but there are records of patients with severe classical forms who died past the second decade of life. Because of this, it is a priority for the clinical specialists and treating physicians to improve the diagnosis algorithms in order to shorten time before establishment of the specific therapeutic plan and the appropriate genetic counseling for the families.

Conflict of interests:

The authors declare that they have no conflict of interests

References

1. Pelizaeus F. U"ber eine eigentu"mliche Form spastischer La"hmung mit cerebral Erscheinungen auf heredita"rer Grundlage. Arch Psychiatr Nervenkr. 1885; 16: 698-710.

2. Merzbacher L. Eine eigenartige familia "re-heredita" re Erkrankungsform (Aplasia axialis extracorticalis congenita). Z Ges Neurol Psychiatr. 1910; 3: 1-138.

3. Gencic S, Abuelo D, Ambler M, Hudson LD. Pelizaeus -Merzbacher Disease: An X - linked Neurologic Disorder of Myelin Metabolism with a Novel Mutation in the Gene Encoding Proteolipid Protein. Am J Hum Genet. 1989; 45: 435-42.

4. Genetics Home Reference. Gene PLP1. Fecha de Consulta: Agosto 01 de 2015. NIH: USA. 2008. Disponible en: http://ghr. nlm.nih.gov/gene/PLP1.

5. Hofman-Zacharska D, Mierzewska H, Szczepanik E, Poznanski J, Mazurczak T, Jakubiuk-Tomaszuk A, *et al.* The espectrum of PLP1 gene mutations in patients with classical form of the Pelizaeus Merzbacher disease. Developmental Period Medicine. 2013; XVII(4): 293-300.

6. Hobson GM, Garbern JY. Pelizaeus-Merzbacher disease, Pelizaeus-Merzbacher-like disease 1, and related hypomyelinating disorders. Semin Neurol. 2012; 32(1): 62-7.

7. Lee E, Yum M, Choi H, Yoo H, You SJ, Lee EH, *et al.* Magnetic resonance imaging and spectroscopic analysis in 5 cases of Pelizaeus-Merzbacher disease: metabolic abnormalities as diagnostic tools. Korean J Pediatr. 2012; 55(10): 397-402.

8. Inoue K. PLP1-related inherited dysmyelinating disorders: Pelizaeus-Merzbacher disease and spastic paraplegia type 2. Neurogenetics. 2005; 6: 1-16. 9. Hobson GM, Kamholz J. PLP1-Related Disorders. In: Adam MP, Ardinger HH, Pagon RA, *et al.* Gene Reviews. Seattle (WA): University of Washington, Seattle; 2018. Available from: https://www.ncbi.nlm.nih.gov/books/NBK1182/

10. Boulloche J, Aicardi J. Pelizaeus-Merzbacher disease: clinical and nosological study. J Child Neurol. 1986;1: 233-9.

11. Bonkowsky JL, Nelson C, Kingston JL, Filloux FM, Mundorff MB, Srivastava R. The burden of inherited leukodystrophies in children. Neurology. 2010;75: 718-25.

12. Garbern JY, Yool DA, Moore GJ, Wilds IB, Faulk MW, Klugmann M, *et al.* Patients lacking the major CNS myelin protein, proteolipid protein 1, develop length-dependent axonal degeneration in the absence of demyelination and inflammation. Brain. 2002;125:551-61.

13. Laukka JJ, Stanley JA, Garbern JY, Trepanier A, Hobson G, Lafleur T, *et al.* Neuroradiologic correlates of clinical disability and progression in the X-Linked leukodystrophy Pelizaeus-Merzbacher disease. J Neurol Sci. 2013; 335(0): 75-81.

14. Diehl HJ, Schaich M, Budzinski RM, Stoffel W. Individual exons encode the integral membrane domains of human myelin proteolipid protein. Proc Nat Acad Sci. 1986;83:9807-11.

15. Yool DA, Edgar JM, Montague P, Malcolm S. The proteolipid protein gene and myelin disorders in man and animal models. Hum Molec Genet. 2000; 9:987-92.

16. Stoffel W, Hillen H, Giersiefen H. Structure and molecular arrangement of proteolipid protein of central nervous system myelin. Proc Nat Acad Sci. 1984; 81: 5012-6.

17. Hobson GM, Davis AP, Stowell NC, Kolodny EH, Sistermans EA, de Coo IFM, *et al.* Mutations in noncoding regions of the proteolipid protein gene in Pelizaeus-Merzbacher disease. Neurology. 2000;55:1089-96.

18. Gow A, Lazzarin RA. A cellular mechanism governing the severity of Pelizaeus-Merzbacher disease. Nat Genet. 1996;13:422-8.

19. Cailloux F, Gauthier-Barichard F, Mimault C, Isabelle V, Courtois V, Giraud G, *et al.* Genotype-phenotype correlation in inherited brain myelination defects due to proteolipid protein gene mutations. Eur J Hum Genet. 2000;8:837-45.

20. Grossi S, Regis S, Biancheri R, Mort M, Lualdi S, Bertini E, *et al.* Molecular genetic analysis of the PLP1 gene in 38 families with PLP1-related disorders: identification and functional characterization of 11 novel PLP1 mutations. Orphanet J Rare Dis. 2011; 6:40. doi: 10.1186/1750-1172-6-40.

21. UniProt. KB - P60201 (MYPR_HUMAN). UniProt Consortium. Accessed: 03 August 2015. Available from: http://www.uniprot.org/uniprot/P60201.

22. Woodward K, Kendall E, Vetrie D. Variation in PLP gene duplications causing Pelizaeus-Merzbacher disease. Am J Hum Genet. 1998; 63:A394.

23. Combes P, Bonnet-Dupeyron MN, Gauthier-Barichard F, Schiffmann R, Bertini E, Rodriguez D, *et al.* PLP1 and GPM6B intragenic copy number analysis by MAPH in 262 patients with hypomyelinating leukodystrophies: identification of one partial triplication and two partial deletions of PLP1. Neurogenetics. 2006;7:31-7.

24. Wolf NI, Sistermans EA, Cundall M, Hobson GM, Davis-Williams AP, Palmer R, *et al.* Three or more copies of the proteolipid protein gene PLP1 cause severe Pelizaeus-Merzbacher disease. Brain. 2005;128:743-51.

Colomb Med. (Cali) 49(2): 182-187